



CASE REPORT

REVISED Case Report: Recurrent hypokalemic periodic paralysis associated with distal renal tubular acidosis (type 1) and hypothyroidism secondary to Hashimoto’s thyroiditis [version 2; referees: 2 approved]

Previously titled: Case Report: Recurrent hypokalemic periodic paralysis associated with distal renal tubular acidosis (type 1) and hypothyroidism secondary to thyroiditis

E. Dante Meregildo-Rodríguez ¹, Virgilio E. Failoc-Rojas ^{1,2}

¹Servicio de Medicina Interna y emergencia, Hospital Regional Lambayeque, Lambayeque, Peru

²Unidad de Investigación para la Generación y Síntesis de Evidencias en Salud, Universidad San Ignacio de Loyola, Lima, Peru

v2 **First published:** 30 Jul 2018, 7:1154 (<https://doi.org/10.12688/f1000research.15662.1>)
Second version: 03 Jan 2019, 7:1154 (<https://doi.org/10.12688/f1000research.15662.2>)
Latest published: 15 Jan 2019, 7:1154 (<https://doi.org/10.12688/f1000research.15662.3>)

Abstract

Background: Hypokalemic periodic paralysis (HypoKPP) is characterized by transient episodes of flaccid muscle weakness. We describe the case of a teenaged boy with HypoKPP and hyperthyroidism due to Hashimoto's thyroiditis with initial manifestation of renal tubular acidosis. This combination is rare and little described previously in men.

Case presentation: A 17-year-old boy was admitted after three days of muscular weakness and paresthesia in the lower limbs with an ascending evolution, leading to prostration. Decreased strength was found in the lower limbs without a defined sensory level, reduced patellar and ankle reflexes. Positive antithyroid antibodies were found. He received hydration treatment, IV potassium and levothyroxine, with which there was a clinical improvement. Other examinations led to the diagnosis of type 1 renal tubular acidosis.

Conclusion: HypoKPP is a rare disorder characterized by acute episodes of muscle weakness. Type 1 renal tubular acidosis can occur as a consequence of thyroiditis, which is explained by the loss of potassium. This combination is unusually rare, and has not been described before in men. The etiopathogenesis of the disease as well as a dynamic explanation of what happened with the patient are discussed in this report.

Keywords

hypokalemic periodic paralysis; distal renal tubular acidosis (type 1); hypothyroidism; Hashimoto Disease

Open Peer Review

Referee Status:

	Invited Referees	
	1	2
REVISED version 3 published 15 Jan 2019		
REVISED version 2 published 03 Jan 2019		 report
version 1 published 30 Jul 2018	 report	 report

1 **Cristian Díaz-Vélez** , Instituto de Investigación, Facultad de Medicina Humana, Universidad de San Martín de Porres, Peru
Hospital Nacional Almanzor Aguinaga Asenjo EsSalud, Peru

2 **Stalin Viswanathan** , JIPMER, India

Discuss this article

Comments (0)

Corresponding author: Virgilio E. Failoc-Rojas (virgiliofr@gmail.com)

Author roles: **Meregildo-Rodríguez ED:** Conceptualization, Data Curation, Formal Analysis, Investigation, Methodology, Resources, Supervision, Validation, Visualization, Writing – Original Draft Preparation, Writing – Review & Editing; **Failoc-Rojas VE:** Conceptualization, Data Curation, Formal Analysis, Investigation, Methodology, Resources, Supervision, Validation, Writing – Original Draft Preparation, Writing – Review & Editing

Competing interests: No competing interests were disclosed.

Grant information: The author(s) declared that no grants were involved in supporting this work.

Copyright: © 2019 Meregildo-Rodríguez ED and Failoc-Rojas VE. This is an open access article distributed under the terms of the [Creative Commons Attribution Licence](#), which permits unrestricted use, distribution, and reproduction in any medium, provided the original work is properly cited.

How to cite this article: Meregildo-Rodríguez ED and Failoc-Rojas VE. **Case Report: Recurrent hypokalemic periodic paralysis associated with distal renal tubular acidosis (type 1) and hypothyroidism secondary to Hashimoto's thyroiditis [version 2; referees: 2 approved]** *F1000Research* 2019, 7:1154 (<https://doi.org/10.12688/f1000research.15662.2>)

First published: 30 Jul 2018, 7:1154 (<https://doi.org/10.12688/f1000research.15662.1>)

REVISED Amendments from Version 1

It has been corrected according to the suggestions of the 1st and 2nd reviser, both in writing and order, explanations of normal values that are detailed in the table and the manuscript and adds a bibliographic reference on a case report in a male.

Information about patient history that was not of interest is added, as well as an explanation about the physical examination (no goiter was palpated) and laboratory results (metabolic acidosis). It explains the tools of diagnostic help (ECG and the explanation that it was not possible to use TTKG) and the discussion with other probable diagnoses (Gitelman) and this is discussed and corrected in the manuscript. The title was also edited to include 'Hashimoto's thyroiditis' instead of just 'thyroiditis'.

This was also answered on the website to each reviewer.

See referee reports

Abbreviations

HypoKPP: hypokalemic periodic paralysis; RTA: renal tubular acidosis; DRTA: distal renal tubular acidosis

Introduction

Hypokalemic periodic paralysis (HypoKPP) is an uncommon neuromuscular disorder characterized by transient episodes of flaccid muscle weakness, and exceptionally, respiratory failure and death^{1,2}. In addition, HypoKPP is the most common type of periodic paralysis, and may be primary (familial or idiopathic) or secondary (acquired)²⁻⁴. Primary HypoKPP occurs when the channelopathies produce potassium intracellular translocation. Secondary HypoKPP is caused by the loss of potassium from kidneys, gastrointestinal tract or skin^{1,5-9}. HypoKPP cases related to thyroid disorders, more frequently thyrotoxicosis, and several autoimmune diseases have been previously reported^{2,3,5}.

Renal tubular acidosis (RTA) is defined as the failure of kidneys to acidify the urine when the glomerular filtration rate is normal or almost normal^{3,9-11}.

We report the case of a teenaged boy with HypoKPP and hypothyroidism due to Hashimoto's thyroiditis with initial manifestation of RTA. This combination is rare and previously has been reported in women^{3,9-12}, and few cases in males¹³.

Case report

A 17-year-old boy, from the region of Cajamarca, high Andean area of Peru, without any relevant medical personal or familial history, was admitted to the Lambayeque Regional Hospital in April, 2017. For three days the patient had muscle weakness and paresthesia in the lower limbs with an ascending evolution and proximal predominance that made his condition worse, leading to prostration and arrival by emergency route. The patient arrived at the hospital awake, hemodynamically stable, with 24 rpm tachypnea. Thyroid gland was not palpable. A neurological physical examination showed weakness in the lower limbs without a defined sensory level, and reduced patellar and ankle reflexes. There was no evidence of bulbar muscle, respiratory and sphincter involvement.

Regarding serum electrolytes upon admission, they showed hypokalemia (1.44 mmol/L [normal values NV: 3.5–4.5 mmol/L]) without sodium, chloride or calcium alterations. Regarding the ancillary examinations upon admission: hematology tests were within the normal range; normal biochemistry values; elevated thyroid stimulating hormone (TSH) of 5.5 mU/ml ([NV]: 0.27–4.2 mU/ml); low free T4 of 0.78 ng/dl (NV: 0.9–1.7 ng/dl).

The patient was evaluated by the Department of Nephrology, Endocrinology and Neurology and diagnosed with hypothyroidism and hypokalemia. He received replacement treatment with normal saline solution, IV potassium and levothyroxine (T4) 25ug/day. On the fourth day of the treatment, he showed normal potassium values (3.7 mmol/L). After the patient's clinical condition improved, one week after his admission to the hospital, he was discharged with diagnoses of hypothyroidism (etiology to be determined) and hypokalemia resolved.

Around five weeks after the patient was discharged, he was examined in the endocrinology office and did not show any symptoms. He was indicated to continue with T4 at 25ug/d. Glucose, urea, creatinine, prolactin, morning serum cortisol, testosterone, follicular stimulating hormone, TSH, and free T4 were determined in serum; all of them within normal range. Antithyroid antibodies were positive: anti-thyroglobulin 445.5 UI/ml, anti-TPO 48.20 UI/ml. The following elements were analyzed in 24 hour urine sample: sodium 255.66 mEq., chloride 55.1 mEq., and potassium 89 mEq. Urine test: leukocytes 1–3/field, red blood cells 1–3/field, density 100.5, pH 8, glucose, blood, proteins and leukocyte esterase, all of them negative. Kidney echography: Kidneys maintained their size with multiple images compatible with nephrocalcinosis, bilateral and vesical renal lithiasis. Contrast-enhanced CT of sella turcica was normal. Electrocardiogram: bradycardia (heart rate 52 bpm), signs compatible with hypokalemia (ST-segment descent, prominent U waves and pseudo-prolongation of the QT interval). No low voltage complexes were observed.

A left-sided X-ray (Figure 1) shows the bone age corresponding to 13 years and 6 months according to the Greulich and Pyle method¹⁴. From this, it can be concluded that the diagnosis is secondary hyperthyroidism to thyroiditis and distal RTA.

Three months after the first episode, over a three week period, the patient stopped the intake of levothyroxine. Around one week later, a new episode of progressive muscle weakness occurred again, which was similar to the previous one. Two days later, the patient was evaluated at a private consultation. The administration of T4 at 50 ug/day was recommend. The symptoms continued progressing, and 5 days later, the patient was admitted again to our hospital by emergency presenting with flaccid quadriplegia with predominance in the lower limbs.

Laboratory tests on second admission: normal hematology values; normal biochemistry values. Urine tests: leukocytes 10–12/field, red blood cells 1–3/field, density 100.5, pH 8, glucose, blood, proteins, and leukocyte esterase, all of them negative. No



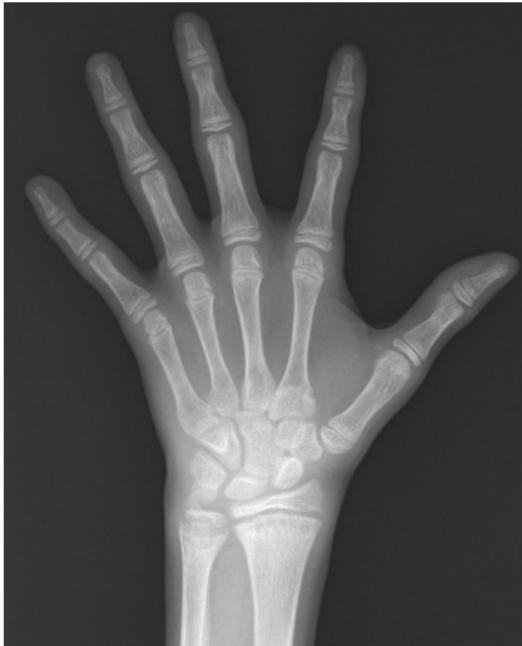

Figure 1. X-ray of the left hand of the patient with hypokalemic periodic paralysis. It showed a bone at the age of 13 years and 6 months.

provocation tests or genetic studies were performed in search of channelopathies. A urine culture and a thorax x-ray were conducted, and both of them showed a normal outcome. Blood gases and serial electrolytes tests shown in Table 1 were also performed. Periodic hypokalemic paralysis was diagnosed in addition to the previous diagnoses.

He received treatment with IV potassium, IV sodium bicarbonate and T4 25ug/day. The patient improved clinically and was discharged at day five, with T4 25 ug/day. We could not analyze trans-tubular potassium gradient because this test was not available in our hospital. Follow up is every three months with nephrology and internal medicine departments. After continued treatment with T4 was maintained by the patient, no additional oral bicarbonate administration was necessary.

Discussion and conclusions

Thyrotoxicosis is the most common secondary cause of HypoKPP; while hypothyroidism is an extremely rare cause of HypoKPP^{6,8}.

RTA is a rare cause of HypoKPP^{6,9-12}. Table 5 in the paper by Rodríguez Soriano (2002)¹⁵ summarizes the different characteristics of types of RTA, leading us to conclude that our patient had distal RTA (DRTA). DRTA is the most common form of RTA. In adults, the most common causes of DRTA are autoimmune disorders such as hyperthyroidism, hypothyroidism, Hashimoto's thyroiditis, rheumatoid arthritis, Sjögren syndrome, systemic lupus erythematosus, and type 1 diabetes mellitus³⁻⁵. However, autoimmune diseases rarely cause DRTA with severe hypokalemia²⁻⁴, but this was observed in the case we report here.

Table 1. Blood gases and electrolytes in the second admission of the patient at two time points.

	07-2017	07-2017 (72 hours later)
BGA (FiO ₂ 0,21)		
pH (7.35-7.45)	7.22	7.35
pO ₂ (75-100 mmHg)	103.8	106.4
PCO ₂ (35-45 mmHg)	22.8	24.3
HCO ₃ (22-28 mmol/L)	13.9	21.0
Na ⁺ (135-145 mmol/L)	141.3	144.5
K ⁺ (3.5-5.0 mmol/L)	1.98	4.07
Cl ⁻ (98-106 mmol/L)	118.1	115.0
Ca ²⁺ (1.10-1.35 mmol/L)	1.09	1.25
Mg ²⁺ (0.65-1.05 mmol/L)	0.54	0.51
EB (-2 to +2 mmol/L)	-10.9	-4.7
GAP (8-12 mmol/L)	9.33	8.5

BGA: Blood Gas Analysis

The excretion of H⁺ is carried out by the intercalated alpha cells (type A) of the distal nephron (distal convoluted tubule and cortical collecting tubule) by means of H⁺-ATPase luminal pumps, and to a lesser extent, H⁺-K⁺-ATPase pumps. The secretion of K⁺, is carried out fundamentally, by the main cells in the collecting tubules^{10,11}. In hypothyroidism, the number and functioning of these pumps are reduced, which causes a reduction of the excretion of H⁺, exacerbating the acidosis produced by RTA. The treatment with thyroid hormone increases the activity of these cellular pumps^{4,12}. Since Hashimoto's thyroiditis is the most common cause of hypothyroidism, DRTA could be an underdiagnosed condition associated¹². DRTA associated with non-autoimmune hyperthyroidism has been also described³.

It is most common that the hereditary forms of DTAR produce bone demineralization, which can cause osteoporosis and osteomalacia in adults, and rickets and growth delay in children^{3,4,10,12}. A bone age retardation of >2 years, in the absence of endocrine deficiency, suggests a constitutional growth delay; while a bone age retardation >3 years is considered pathological^{11,16}. Our patient showed a bone age >3 years.

DTAR is associated with hypercalciuria, hypocitraturia, nephrolithiasis, nephrocalcinosis, chronic interstitial nephritis, and progressive renal failure^{3-5,10,12}. Severe complications of chronic acidosis like myocardial failure, lethargy and coma are rare⁹. Although HypoKPP associated with P(proximal)TAR have been previously described, the HypoKPP associated with DTAR is more common, more abrupt and more severe⁷.

In HypoKPP, whether by potassium movement into cells or by potassium loss, the resulting hypokalemia reduces the resting membrane potential and blocks the action potential^{1,2}. The paralytic attacks occur suddenly with localized or generalized weakness, and can last from one hour to days^{1,6}. Muscle

weakness is predominantly proximal and more in the legs than arms, and hyporeflexia is typical. Sensitivity and consciousness are preserved and it is uncommon that extra-ocular, facial, bulbar and sphincter muscles are involved^{1,2,4}.

ECGs can show signs of hypokalemia, including ST depression, decrease of the amplitude of the T-wave and an increase of the amplitude of the U-waves; but arrhythmias such as atrial fibrillation, supraventricular paroxysmal tachycardia, or ventricular fibrillation are not common^{1,6}. Our patient showed pseudo-QT prolongation due to the presence of U-wave in the QT segment. However, when QT is measured in aVL, where the U-wave is less prominent, the actual QTc value is obtained and it was normal.

In the present case, we didn't find any other obvious cause of hypokalemia, apart from the DRTA. The possibility of hypokalemic tubulopathies losing salt (Gitelman syndrome and Bartter syndrome) are less probable since they typically present with metabolic alkalosis, hyponatremia and elevated potassium levels; and also because there was no known familial history of any kidney disorder. Other rare causes of periodic paralysis that occur with hypokalemia, such as thyrotoxic periodic paralysis and Andersen's syndrome, are unlikely given the case presentation. The first of these disorders present with thyrotoxicosis and the second presents with dysmorphic features, ventricular arrhythmias, and a long QT interval with normal, high, or low serum potassium¹.

In our patient, two secondary HypoKPP causes that were extremely rare were found, the secondary hypothyroidism to Hashimoto's thyroiditis and distal RTA. HypoKPP and DRTA diagnosis was established for that patient with a clinical condition associated with severe hypokalemia. The DTAR diagnosis is fully supported by the presence of hyperchloremic metabolic

acidosis, severe hypokalemia, alkaline urine, positive urine anion gap, nephrolithiasis, nephrocalcinosis and polyuria, with normal renal function. In addition, according to the anthropometry of the patient, he failed to thrive and had a bone age retardation of 3.5 years, both conditions typically associated with DRTA. The diagnosis of autoimmune hypothyroidism is evident due to the results of the thyroid profile.

DRTA requires the administration of alkaline salts to correct the acidosis. Sodium bicarbonate should be administered again (1–2 mEq/kg/d) to help to satisfy the alkali requirements and compensate the bicarbonate loss^{4,5}. In addition, oral and IV potassium must be administered again. Our patient responded well to the oral and IV potassium, IV sodium bicarbonate and thyroid hormone replacement treatment. The different differential diagnoses in patients with muscle weakness episodes should be taken into account. Despite not having provocation tests or genetic tests, the clinic and laboratory led to the success of the treatment

Consent

Written informed consent was obtained from the patient for publication of this case report and any accompanying images.

Data availability

All data underlying the results are available as part of the article and no additional source data are required.

Grant information

The author(s) declared that no grants were involved in supporting this work.

Acknowledgements

To Alvaro Taype-Rondan for comments on the article

References

- Witterdink JL: **Hypokalemic periodic paralysis**. In: UpToDate, Post TW (Ed), UpToDate, Waltham, MA. [Reference Source](#)
- Velarde-Mejía Y, Gamboa-Cárdenas R, Ugarte-Gil M, et al.: **Hypokalemic Paralysis: A Hidden Card of Several Autoimmune Diseases**. *Clin Med Insights Arthritis Musculoskelet Disord*. 2017; **10**: 117954411722763. [PubMed Abstract](#) | [Publisher Full Text](#) | [Free Full Text](#)
- Koul PA, Wahid A: **Distal renal tubular acidosis and hypokalemic paralysis in a patient with hypothyroidism**. *Saudi J Kidney Dis Transpl*. 2011; **22**(5): 1014–1016. [PubMed Abstract](#)
- Basak RC, Sharkawi KM, Rahman MM, et al.: **Distal renal tubular acidosis, hypokalemic paralysis, nephrocalcinosis, primary hypothyroidism, growth retardation, osteomalacia and osteoporosis leading to pathological fracture: a case report**. *Oman Med J*. 2011; **26**(4): 271–274. [PubMed Abstract](#) | [Publisher Full Text](#) | [Free Full Text](#)
- Goyal G, Kant R, Vajpayee A: **Hypokalemic respiratory paralysis due to distal renal tubular acidosis as the presenting manifestation of Sjögren's syndrome**. *Journal of Acute Medicine*. 2014; **4**(1): 49–52. [Publisher Full Text](#)
- Sinha U, Sengupta N, Sinharay K, et al.: **Recurrent hypokalemic paralysis: An atypical presentation of hypothyroidism**. *Indian J Endocrinol Metab*. 2013; **17**(1): 174–176. [PubMed Abstract](#) | [Publisher Full Text](#) | [Free Full Text](#)
- Singh ThK, Sangme N, Singh LN, et al.: **Hypokalemic Periodic Paralysis Associated with Hypothyroidism**. *IJPMR*. 2012; **23**(2): 79–81. [Reference Source](#)
- Gündüz E, Zengin Y, Dursun R, et al.: **Hypokalemic Periodic Paralysis Due To Distal Renal Tubular Acidosis**. *Eur J Gen Med*. 2015; **12**(2): 164–166. [Publisher Full Text](#)
- Finn BC, Young P, Bruetman JE, et al.: **[Hypokalemia, distal renal tubular acidosis, and Hashimoto's thyroiditis]**. *Nefrologia*. 2008; **28**(5): 569–70. [PubMed Abstract](#)
- Emmett M, Palmer BF, Sterns RH, et al.: **Etiology and diagnosis of distal (type 1) and proximal (type 2) renal tubular acidosis**. In: UpToDate, Post TW (Ed), UpToDate, Waltham, MA. [Reference Source](#)
- Escobar L, Mejía N, Gil H, et al.: **Distal renal tubular acidosis: a hereditary disease with an inadequate urinary H⁺ excretion**. *Nefrologia*. 2013; **33**(3): 289–96. [PubMed Abstract](#) | [Publisher Full Text](#)
- Suzanne M, Martin D, Eddine TA, et al.: **Hypokalemia paralyzing revealing a rare association of autoimmune diseases: type 1 diabetes, thyroiditis and**

- tubulopathy about a case.** *IOSR Journal Of Pharmacy.* 2015; 5(8): 5–7.
[Reference Source](#)
13. Kadeeja N, Senthilnathan N, Viswanathan S, *et al.*: **Sporadic hypothyroidism-related hypokalemic paralysis: Diagnosis in a resource-poor setting.** *J Family Med Prim Care.* 2017; 6(4): 862–4.
[PubMed Abstract](#) | [Publisher Full Text](#) | [Free Full Text](#)
14. Greulich WW, Pyle SI: **Radiographic atlas of skeletal development of the hand and wrist.** 2nd edn. Stanford University Press, Stanford. 1959.
[Reference Source](#)
15. Rodríguez Soriano J: **Renal tubular acidosis: the clinical entity.** *J Am Soc Nephrol.* 2002; 13(8): 2160–70.
[PubMed Abstract](#) | [Publisher Full Text](#)
16. Dahlberg PS, Mosdøl A, Ding KY, *et al.*: **Agreement Between Chronological Age and Bone Age Based on the Greulich and Pyle Atlas for Age Estimation: A Systematic Review [Internet].** Knowledge Centre for the Health Services at The Norwegian Institute of Public Health (NIPH): NIPH Systematic Reviews: Executive Summaries. 2017.
[PubMed Abstract](#)

Open Peer Review

Current Referee Status:  

Version 2

Referee Report 07 January 2019

<https://doi.org/10.5256/f1000research.19283.r42522>



Stalin Viswanathan 

Department of General Medicine, JIPMER, Puducherry, Puducherry, India

The issues have been addressed. A minor two points:

- In the paragraph preceding the hand radiograph, it is mentioned as "Hashimoto's hyperthyroidism" instead of hypothyroidism.
- On many occasions, DRTA and DTAR have been used interchangeably. Uniform abbreviation should be adhered to.

Competing Interests: No competing interests were disclosed.

I have read this submission. I believe that I have an appropriate level of expertise to confirm that it is of an acceptable scientific standard.

Author Response 11 Jan 2019

Virgilio E Failoc-Rojas, Unidad de Investigación para la Generación y Síntesis de Evidencias en Salud, Universidad San Ignacio de Loyola, Lima, Perú, Peru

Thank you very much for your suggestions, they have been accepted and modified accordingly, the term DRTA is standardized.

Competing Interests: No competing interests were disclosed.

Version 1

Referee Report 26 November 2018

<https://doi.org/10.5256/f1000research.17089.r41009>



Stalin Viswanathan 

Department of General Medicine, JIPMER, Puducherry, Puducherry, India

In the introduction, 3rd paragraph: "... HypoKPP and hyperthyroidism due to Hashimoto..." is written instead of "hypothyroidism".

In the same paragraph: "This combination is rare and previously has only been reported in women". Such a combination has been reported at least once previously in 2017¹. Since I am one coauthor of this paper, I am not sure whether I can insist that this should be quoted.

In the Case report section 2nd paragraph:

- It would have been preferable to mention the hypokalemia first and then mention secondary investigations such as thyroid profile and magnesium/calcium.
- The TSH of 5.5 is normal for many labs. If it was slightly higher than your lab limits, it would be preferable to label it subclinical hypothyroidism, since TSH is <10.
- Family history of thyroid disease or other autoimmune diseases can be mentioned.
- Also, did the patient have a goitre?
- Did the ECG also show low voltage complexes or bradycardia suggestive of hypothyroidism?
- It is not mentioned whether he was treated with bicarbonate supplements on an outpatient basis when a diagnosis of RTA was made.
- Was TTKG considered if the facilities for urine osmolality were available?

In Table 1:

- Magnesium appears low in the table, but in page 4/7 last paragraph, it is mentioned that the patient did not have hypomagnesemia and hence Gitelman was not considered.
- It is also mentioned that Gitelman will have elevated K levels which is untrue. Since the patient had high urine K loss and hypomagnesemia, Gitelman was considered except that ABG showed metabolic acidosis.

References

1. Kadeeja N, Senthilnathan N, Viswanathan S, Aghoram R: Sporadic hypothyroidism-related hypokalemic paralysis: Diagnosis in a resource-poor setting. *J Family Med Prim Care*. 6 (4): 862-864 [PubMed Abstract](#) | [Publisher Full Text](#)

Is the background of the case's history and progression described in sufficient detail?

Yes

Are enough details provided of any physical examination and diagnostic tests, treatment given and outcomes?

Partly

Is sufficient discussion included of the importance of the findings and their relevance to future understanding of disease processes, diagnosis or treatment?

Yes

Is the case presented with sufficient detail to be useful for other practitioners?

Yes

Competing Interests: No competing interests were disclosed.

I have read this submission. I believe that I have an appropriate level of expertise to confirm that it is of an acceptable scientific standard, however I have significant reservations, as outlined above.

Author Response 16 Dec 2018

Virgilio E Failoc-Rojas, Unidad de Investigación para la Generación y Síntesis de Evidencias en Salud, Universidad San Ignacio de Loyola, Lima, Perú, Peru

Dear Dr Stalin.

The editing corrections are corrected in the new version that will be sent.

In addition, the article that suggests will be cited.

There was no family or personal background. This additional information is added to the Case Report.

The patient did not have a goiter. This additional information is added to the Case Report.

The EKG showed bradycardia, but not low-voltage complexes. This additional information is added in the Case Report.

During follow-up after discharge, the patient maintained treatment with T4 and it was not necessary to administer oral bicarbonate.

It was considered, but it was not possible to analyze TTKG (transtubular potassium gradient) since this test is not available in our hospital. This additional information is added to the Case Report.

the result of the serum magnesium was 0.54 and 0.51 mmol / L (our laboratory considers a reference range of 0.65-1.05 mmol / L). Therefore, the patient did present hypomagnesemia.

The reviewer is right in stating that Gitelman syndrome cannot be ruled out, although it is true that the patient did not present with metabolic alkalosis, hyponatremia, and hyperkalemia if he presented hypomagnesemia and it is possible that due to the high losses of potassium in urine The patient will not have hyperkalemia. Therefore, the statement is corrected and reformulated: *In the presents case, we didn't find any other obvious cause of hypokalemia, apart from the DRTA. The possibility of hypokalemic tubulopathies losing salt (Gitelman syndrome and Bartter syndrome) are less probable since they typically present with metabolic alkalosis, hyponatremia, and elevated potassium levels; and also because there was no known familial history of any kidney disorder*".

Competing Interests: No competing interests were disclosed.

Referee Report 31 October 2018

<https://doi.org/10.5256/f1000research.17089.r37480>



Cristian Díaz-Vélez  ^{1,2}

¹ Centro de Investigación en Epidemiología Clínica y Medicina Basada en Evidencias, Instituto de Investigación, Facultad de Medicina Humana, Universidad de San Martín de Porres, Chiclayo, Peru

² Oficina de Inteligencia Sanitaria, Hospital Nacional Almanzor Aguinaga Asenjo EsSalud, Chiclayo, Peru

1. The case report is well written, light and fast reading.
2. The values of potassium are displayed in moles and the normal value in another units, use the same units
3. Specify the importance of bone age for the Case Report

- 4. Try to explain the presence mostly in women
- 5. Develop a diagram "decision making" with the presumptions diagnostic

Is the background of the case’s history and progression described in sufficient detail?

Yes

Are enough details provided of any physical examination and diagnostic tests, treatment given and outcomes?

Yes

Is sufficient discussion included of the importance of the findings and their relevance to future understanding of disease processes, diagnosis or treatment?

Yes

Is the case presented with sufficient detail to be useful for other practitioners?

Yes

Competing Interests: No competing interests were disclosed.

I have read this submission. I believe that I have an appropriate level of expertise to confirm that it is of an acceptable scientific standard.

Author Response 16 Dec 2018

Virgilio E Failoc-Rojas, Unidad de Investigación para la Generación y Síntesis de Evidencias en Salud, Universidad San Ignacio de Loyola, Lima, Perú, Peru

Dear Dr Cristian.

Answering your questions.

- 1) For a new version, the reference values will be added and expressed in mmol/ L
- 2) The delays in bone maturation, evaluable by bone age and the failure of bone growth are typical alterations of distal renal tubular acidosis. This is explained in the penultimate paragraph.
- 3) Most autoimmune disorders, including are more common in women.

Competing Interests: No competing interests were disclosed.

The benefits of publishing with F1000Research:

- Your article is published within days, with no editorial bias
- You can publish traditional articles, null/negative results, case reports, data notes and more
- The peer review process is transparent and collaborative
- Your article is indexed in PubMed after passing peer review

- Dedicated customer support at every stage

For pre-submission enquiries, contact research@f1000.com

F1000Research